

DAPHNE

Hosp Number

Consultant IP

Date exam 02-05-2019

LOWER LIMB COLOUR DUPLEX VENOUS ASSESSMENT

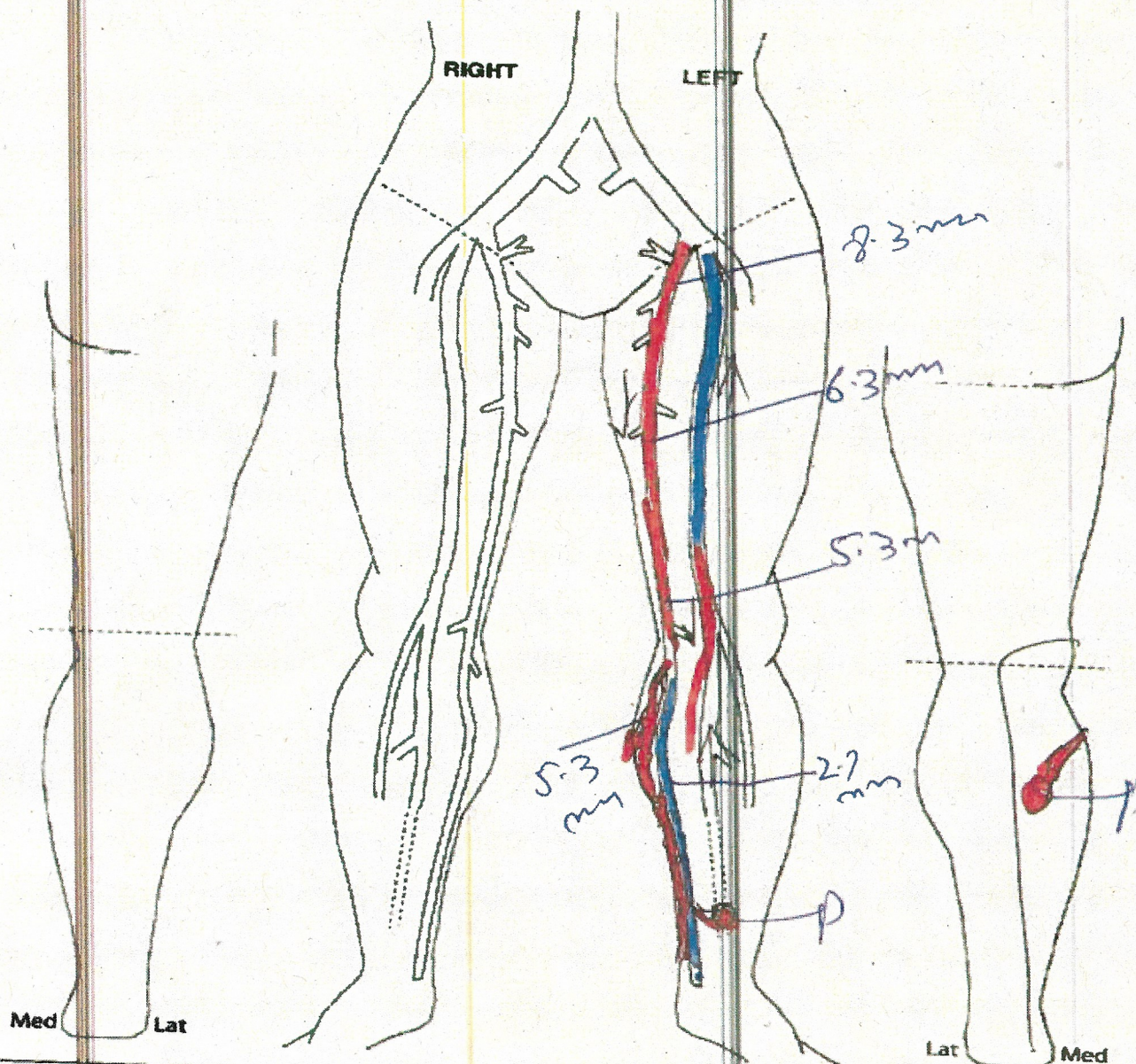

Left ;

LSV is incompetent from SFJ to below knee (dia=5.3mm to 8.3) where it drains in to posterior arch vein (dia=5.3mm), drain in a perforator 8cm above medial malleolus. LSV below knee is competent.

SSV is competent

POP V incompetent and drain in to gastrocnemius vein. ATV, PTV and Femoral vein patent and competent.

Scan performed and reported by: Ikhtlaq Rana